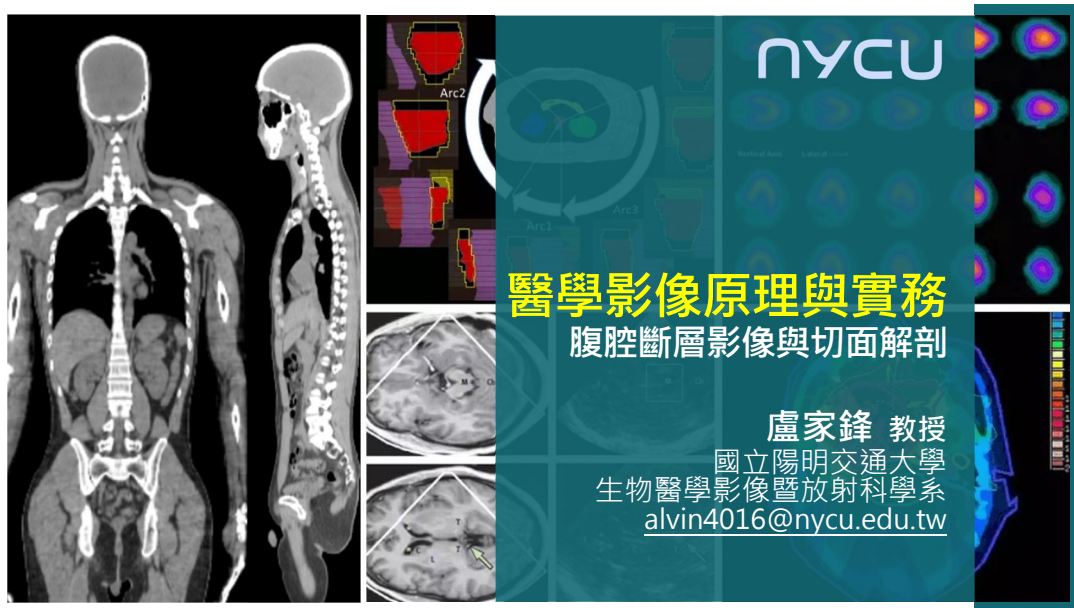




本週學習目標

1. 認識腹腔之影像切面解剖
比較腹腔三維與切面解剖、辨識重要解剖位置與型態
2. 觀察原發性肝細胞癌多時相電腦斷層攝影
了解肝細胞癌與肝臟血流供應之關聯性

Chia-Feng Lu, <http://cflu.lab.nycu.edu.tw>

page 2

觀察與辨識腹腔解剖

3D解剖

電腦斷層

page 3

原發性肝細胞癌(hepatocellular carcinoma, HCC) CT

page 4

Liver Anatomy



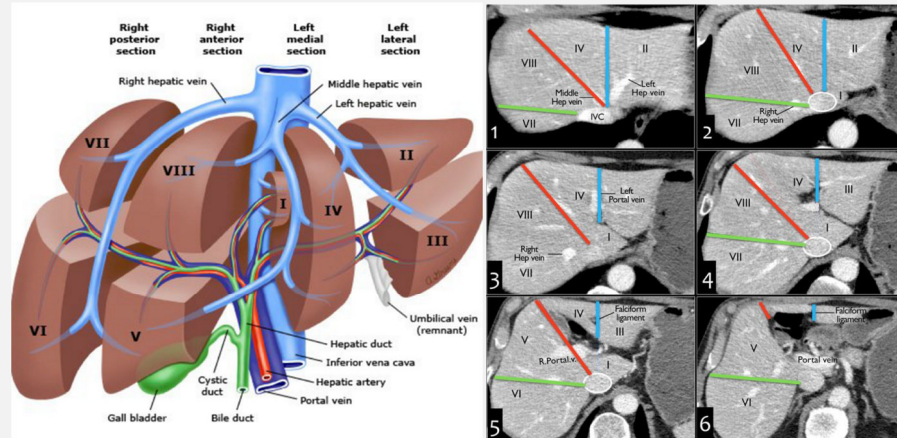

Chia-Feng Lu, <http://cflu.lab.nycu.edu.tw>

page 5

CT Arterial Portography (CTAP) & CT Hepatic Arteriography (CTHA)

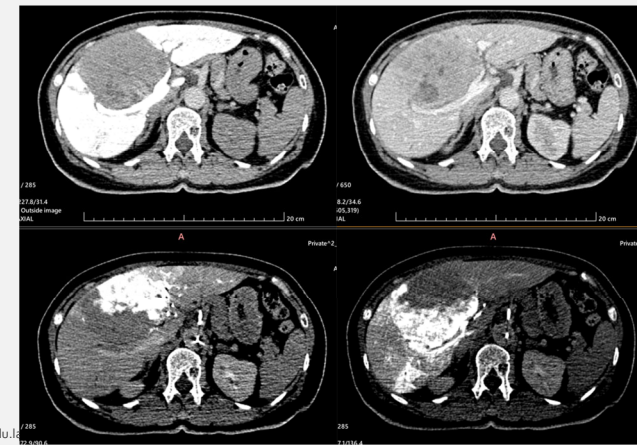

Chia-Feng Lu, <http://cflu.la>

page 6

Interactive Liver Atlas

- **Virtual Liver** <https://pie.med.utoronto.ca/VLiver/index.htm>

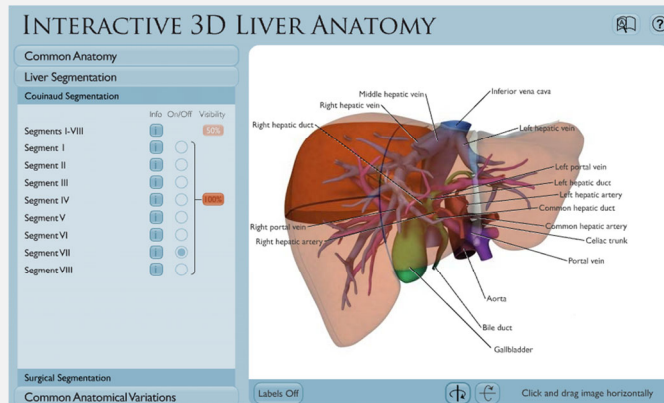

Chia-Feng Lu, <http://cflu.lab.nycu.edu.tw>

page 7

Interactive Liver Atlas

- Portal Circulation



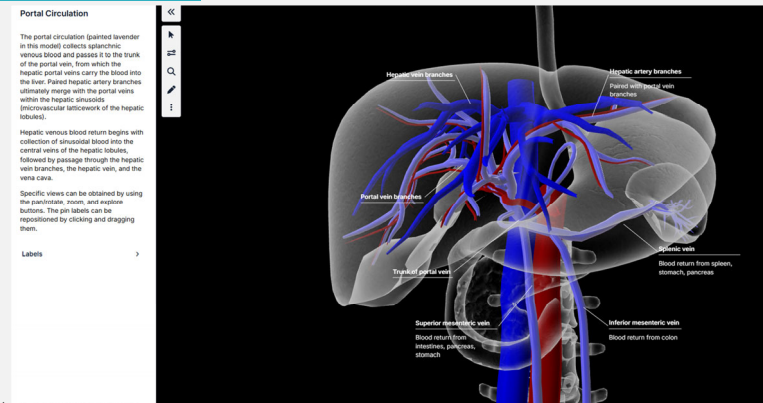

Chia-Feng Lu, <http://chu.iad.nycu.edu.tw>

page 8

Interactive Gastrointestinal Tract Atlas

- MSD MANUAL Gastrointestinal Tract

<https://www.msdmanuals.com/professional/multimedia/3dmodel/gastrointestinal-tract>



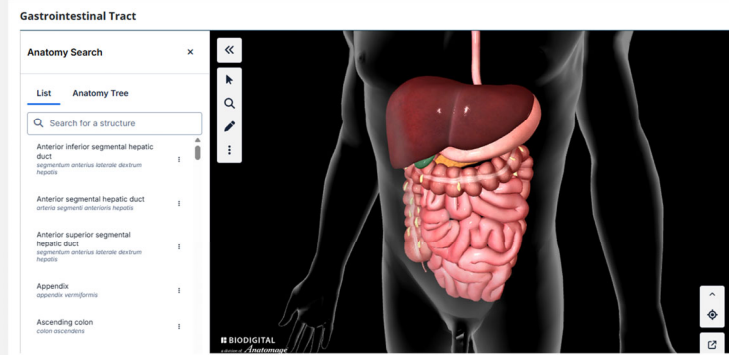

Chia-Feng Lu, <http://cflu.lab.nycu.edu.tw>

page 9



Department of Biomedical Imaging
and Radiological Sciences, NYCU

盧家鋒 教授

國立陽明交通大學 生物醫學影像暨放射科學系

alvin4016@nycu.edu.tw

網頁: <http://cflu.lab.nycu.edu.tw>

Chia-Feng Lu, <http://cflu.lab.nycu.edu.tw>

page 10